



PATIENT

Smokey McLellan

SPECIES

Feline

BREED

DSH

SEX

Male Neutered

AGE

15 years

WEIGHT

13.2lbs

INTERPRETED BY

Maggie Machen
Lamy, DVM
DACVIM (Cardiology)

IMAGING PERFORMED BY

Pamela Harrigan,
RDCS

HOSPITAL NAME

Wignall Animal
Hospital

REFERRING VET

Dr. Detelich

INVOICE

23503

DATE

4/7/22

PRESENTING CLINICAL SIGNS

History: New grade III/VI systolic murmur; no clinical signs. Echocardiogram prior to anesthesia for dental prophylaxis. T4 2.4. BP: 127, 129, 137mmHg. *Sedated with gabapentin and butorphanol.

ECHOCARDIOGRAM FINDINGS

2D, m-mode, color flow and Doppler imaging is available.

Left ventricle: The LV internal diameter is normal with adequate myocardial function. The LV wall thicknesses are highly asymmetric with a borderline septum and marked free wall hypertrophy. The LV myocardium appears remodeled. The papillary muscles are mildly hypertrophied and hyperechoic.

Left atrium: The left atrium and auricle appear normal. No obvious spontaneous contrast is seen.

Mitral valve: The mitral valve is normal in structure and mobility. No systolic anterior motion is seen on color flow; however, 2D is suggestive. No mitral regurgitation.

Aortic valve/Aorta: Aortic valve is normal. Normal outflow velocity, laminar flow. Mild AI.

Right ventricle: Right ventricular appears normal.

Right atrium: The right atrium is normal.

Tricuspid valve: Tricuspid valve is normal with no TR.

Pulmonic valve/Pulmonary artery: The pulmonic valve appears normal in morphology and mobility. Normal pulmonic outflow velocities with laminar flow. No PI.

Pericardium/other: No pericardial or pleural effusion noted. No obvious cardiac masses.

Heart rhythm: ECG reveals a sinus rhythm with an average HR of 188bpm.

2-Dimensional Measurements

Ao diam (cm)	1.0
LA diam (cm)	1.24
LA:Ao (Swe)	1.2
IVS thickness (cm)	0.55
LVID diastole (cm)	1.0
PW thickness (cm)	1.0
LVID systole (cm)	0.24
FS (%)	77

Doppler Measurements

PV Vmax (m/s)	0.94
AoV Vmax (m/s)	1.1
MR Vmax (m/s)	NA
TR Vmax (m/s)	NA
TR PG (mmHg)	NA

INTERPRETATION OF THE FINDINGS

HCM is a rule out diagnosis one a patient is deemed normotensive and euthyroid. Both have already been considered in this case, indicating primary disease. The LA is normal despite severe asymmetric LV hypertrophy, which is unusual. An LVOTO is not confirmed as the cause of the murmur; however, this is suspected on an intermittent basis. Mild aortic insufficiency is identified; however, the BP is normal. No additional issues are identified.

Given these findings, no medications are clearly indicated. That being said, with this degree of hypertrophy an ace inhibitor could be argued. This is for theoretic benefit as long-term outcome has not been shown to be improved with the medication. Discussion with the owners advised.



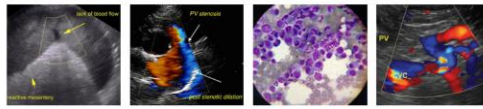

PATIENT
 Smokey McLellan

Prognosis is guarded long-term with risk for recurrent CHF, development of malignant arrhythmias and/or sudden death in the future.

SPECIES
 Feline

- RECOMMENDATIONS**
- If easily medicated, consider ACEI 0.5mg/kg PO q12h for theoretic benefit.
 - Monitoring of sleeping breathing rates at home is recommended as the best way to screen for recurrent CHF at home.
 - Anesthetic risk is considered mild, however judicious IV fluid rates are advised to avoid fluid overload. Additionally, drugs that stimulate heart rate should be avoided unless clinically necessary (glycopyrrolate, atropine). Avoid vasodilators as this may worsen an outflow obstruction (if present). A reasonable protocol includes opioid/benzodiazepine premedication, propofol induction, isoflurane maintenance. Additionally, steroids should be used with caution on older cats, as even a 'normal' geriatric heart can develop evidence of intolerance and fluid retention.

BREED
 DSH

SEX
 Male Neutered

AGE
 15 years

- PLAN**
- A recheck echocardiogram is recommended every 6 months to assess for progression, sooner if issues arise in the interim.

WEIGHT
 13.2lbs

INTERPRETED BY
 Maggie Machen
 Lamy, DVM
 DACVIM (Cardiology)



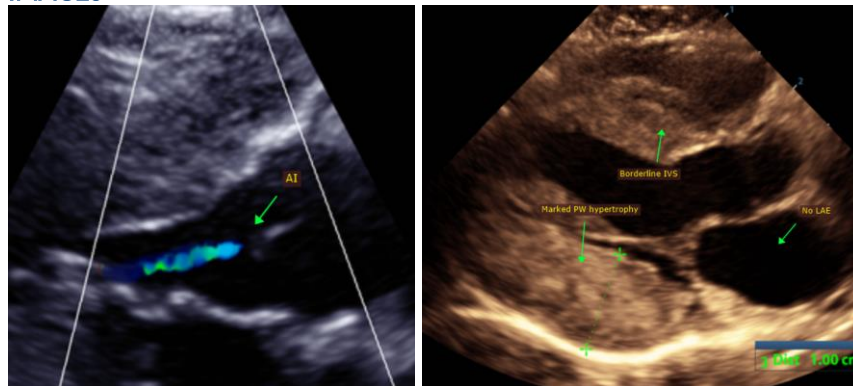

IMAGING PERFORMED BY
 Pamela Harrigan,
 RDCS

HOSPITAL NAME
 Wignall Animal
 Hospital

REFERRING VET
 Dr. Detelich

The information and recommendations provided are based on the images presented by the referring veterinarian. No evaluation can be communicated regarding pathology that was not visible in the image/video clips provided.

Thank you for this referral. This report was generated using transcription software, and minor dictation errors may be present. If the clinical or image interpretation does not parallel your findings or if I can be of any further assistance, please contact me.

Maggie Machen Lamy, DVM
 Diplomate of the American College of Veterinary Internal Medicine (Cardiology)
 info@sonopath.com

INVOICE
 23503

DATE
 4/7/22